La cèl·lula



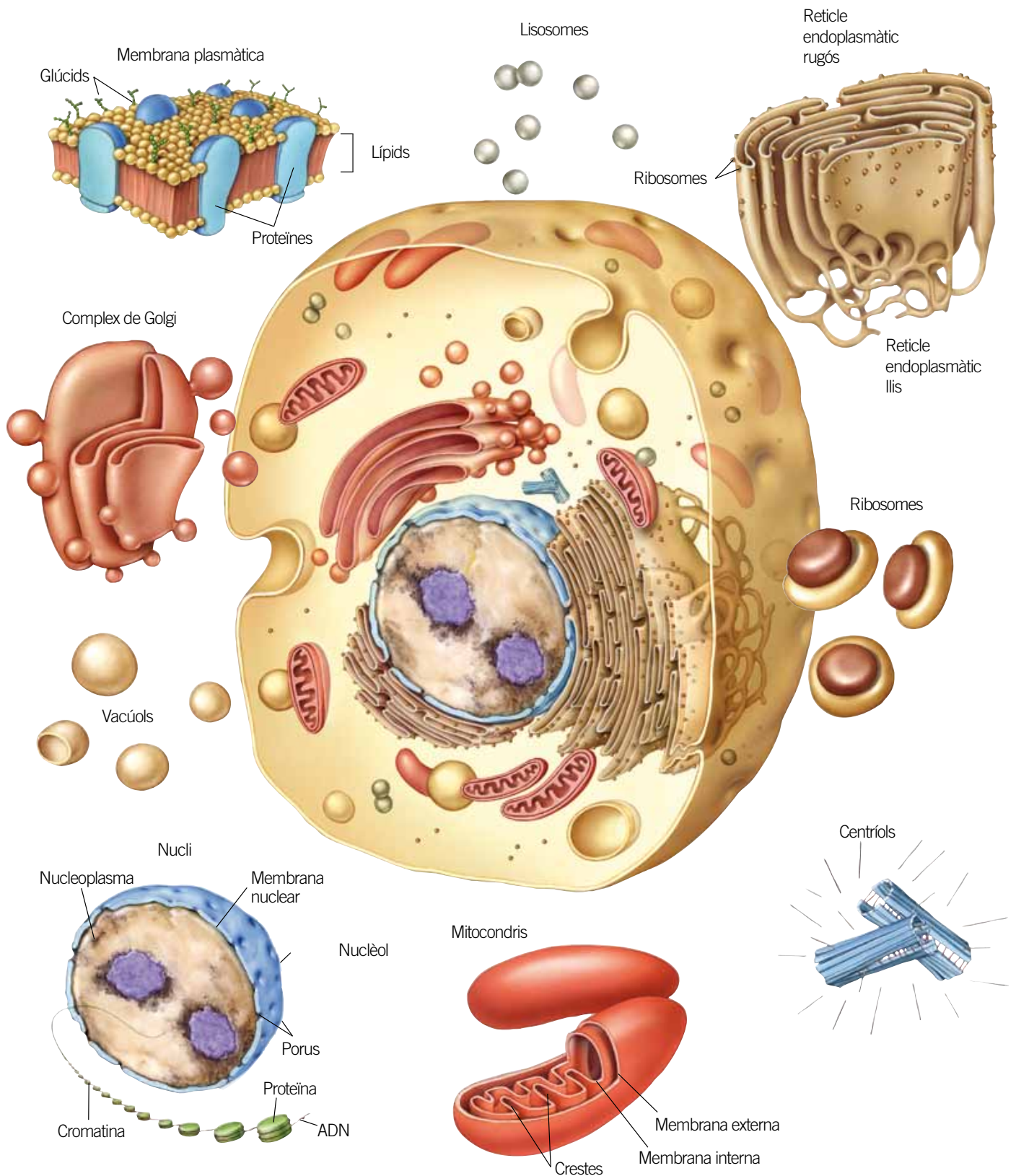

Els teixits



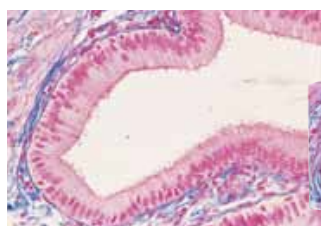

Teixit epitelial simple



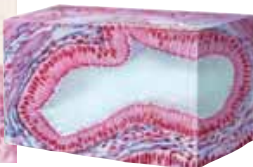

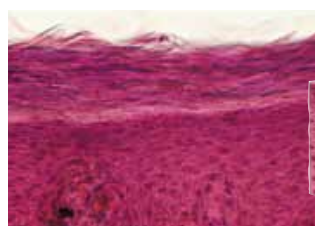

Teixit epitelial estratificat



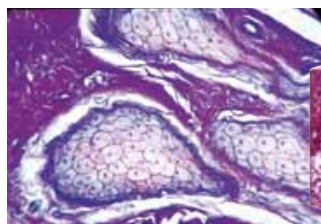

Glàndula sebàcia



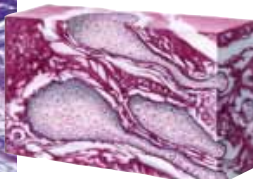

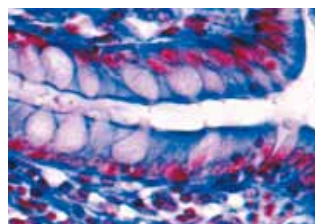

Teixit conjuntiu



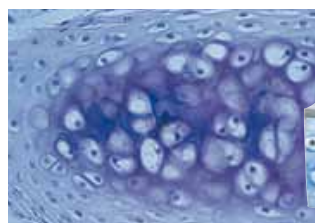

Teixit cartilaginós



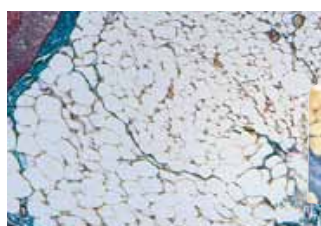

Teixit adipós



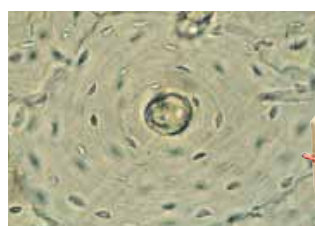

Teixit ossi



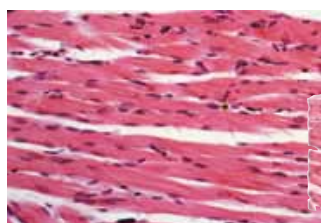

Teixit muscular estriat



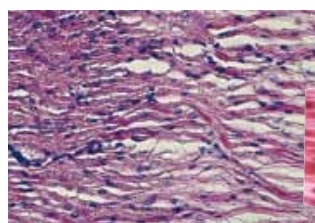

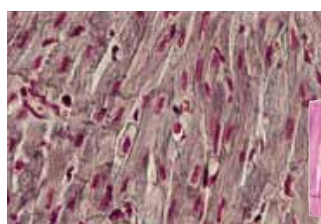

Teixit muscular cardíac

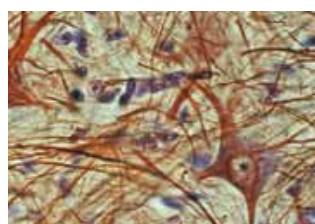

Teixit nerviós



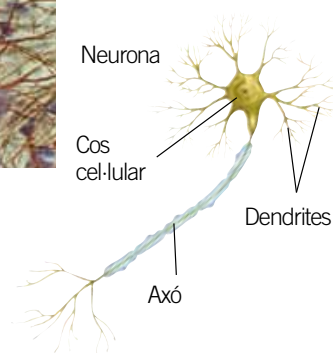

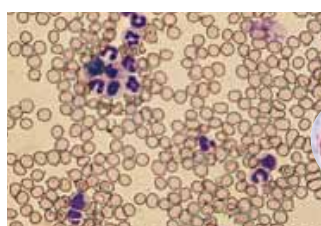

Sang

Leucòcits



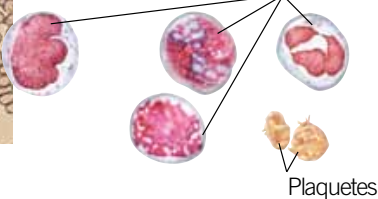

Eritròcits

L'aparell digestiu

Aparell digestiu i glàndules annexes

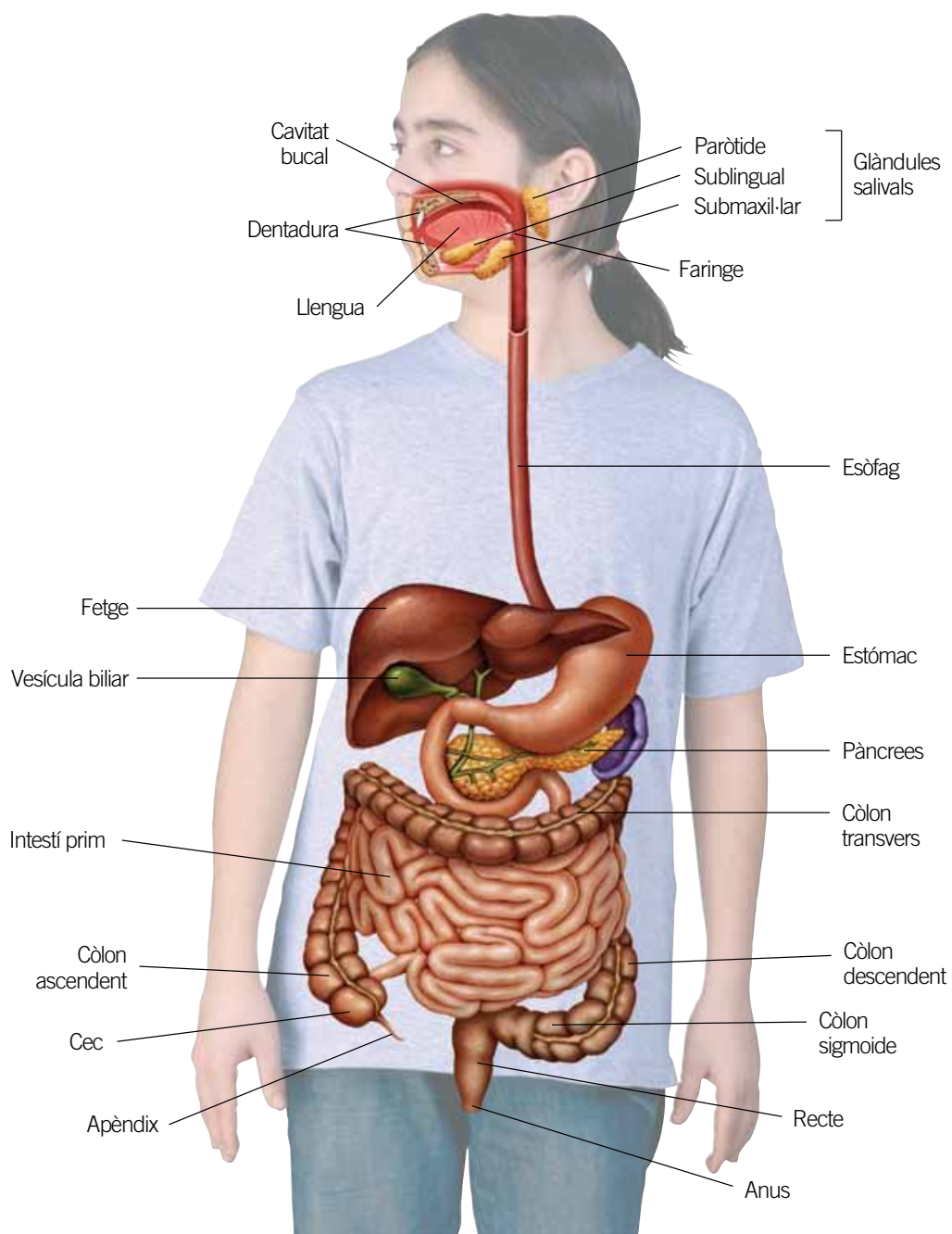

L'aparell digestiu

**Temps de permanència
dels aliments
i mida de cada òrgan**



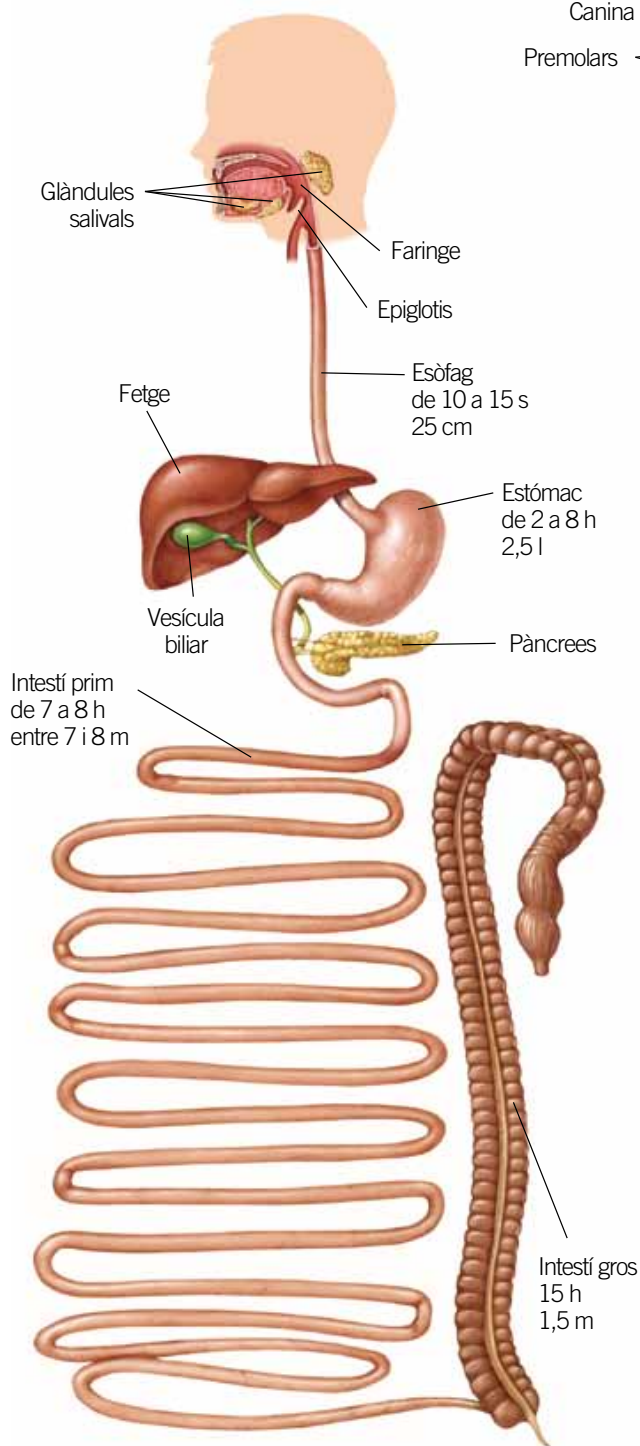

Dentadura infantil



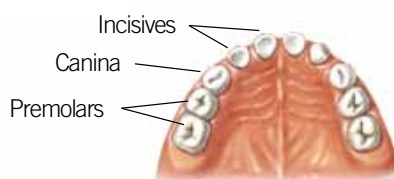

Dentadura adulta



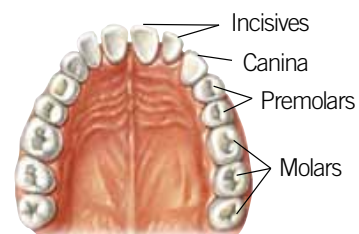

Peces dentals



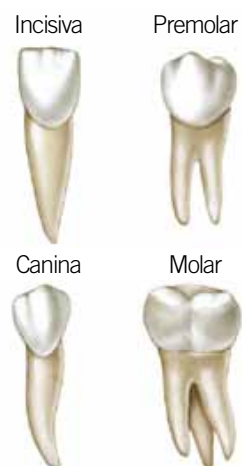

Dent



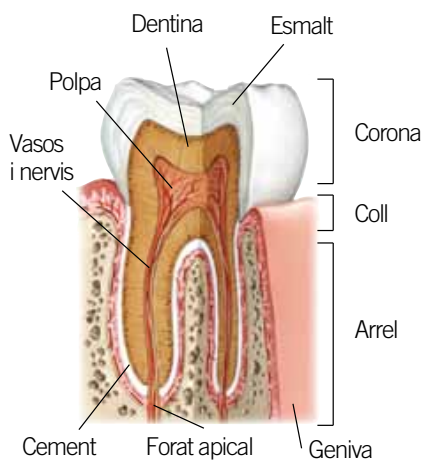

Superfície intestinal



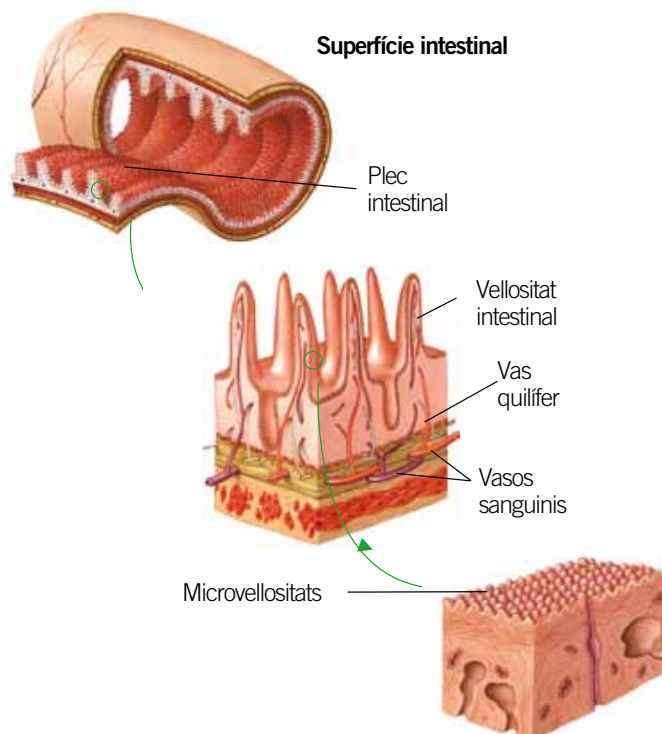

L'aparell respiratori



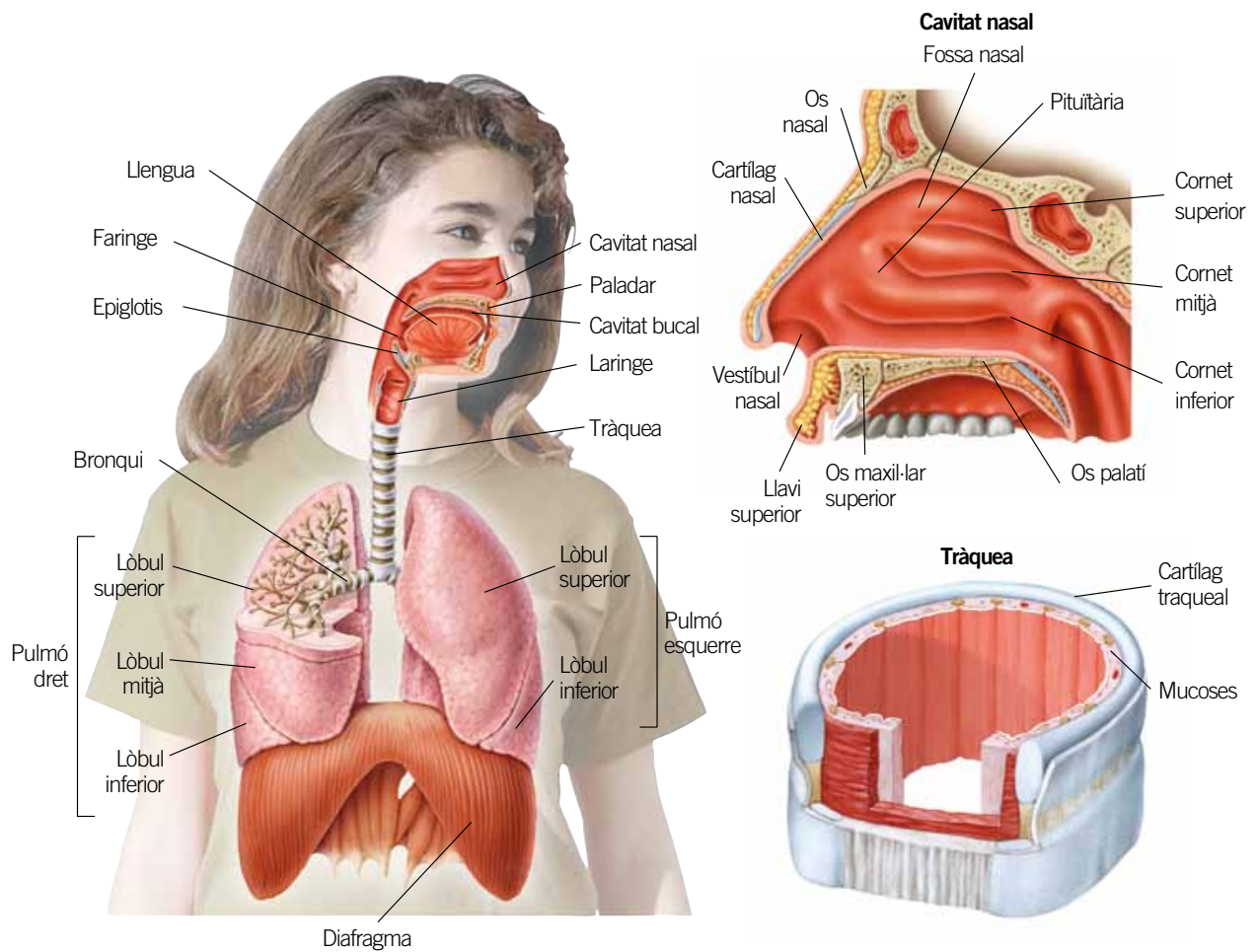

Sacs alveolars



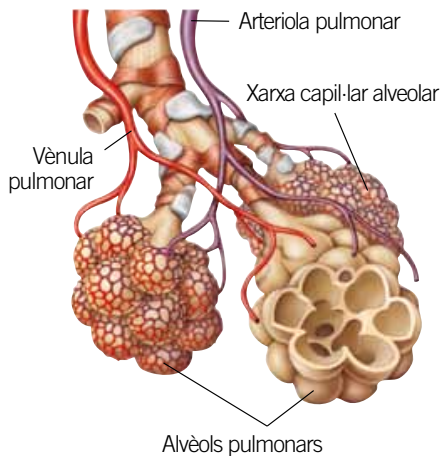

Alvèols



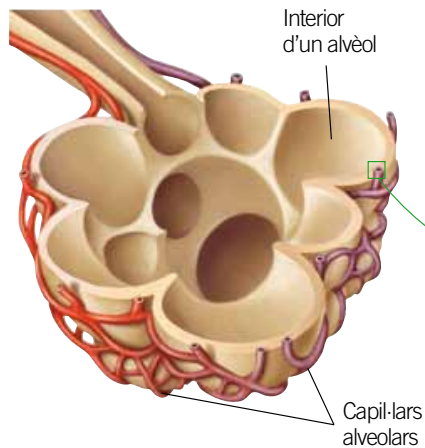

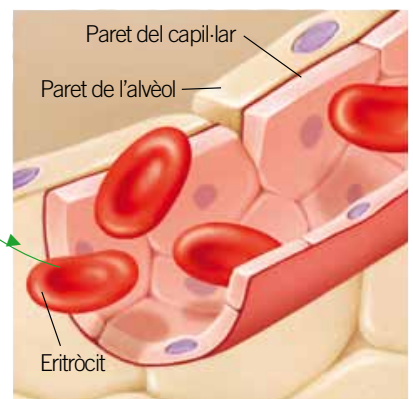

L'aparell excretor



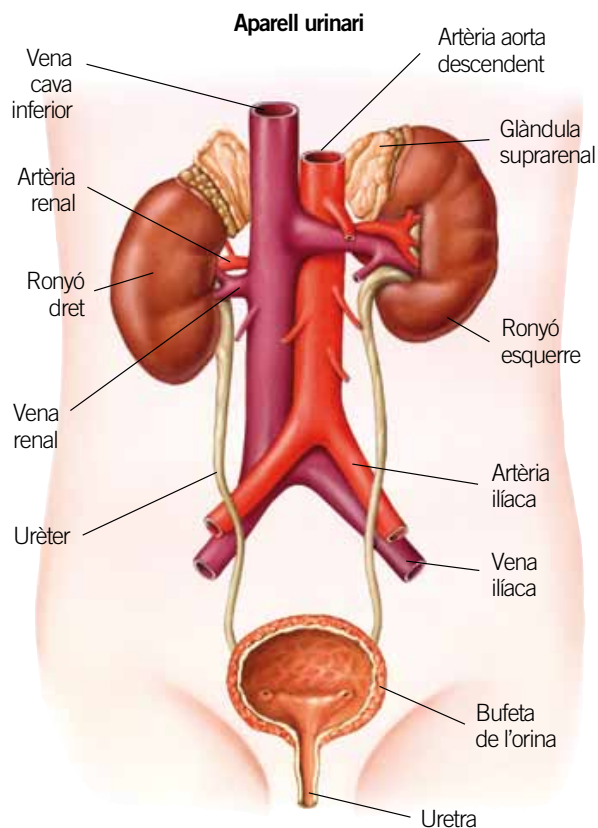

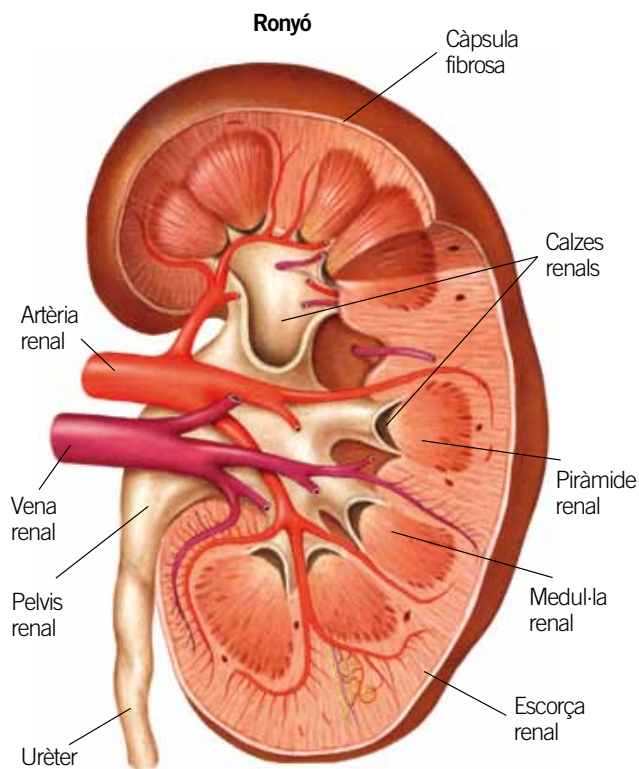

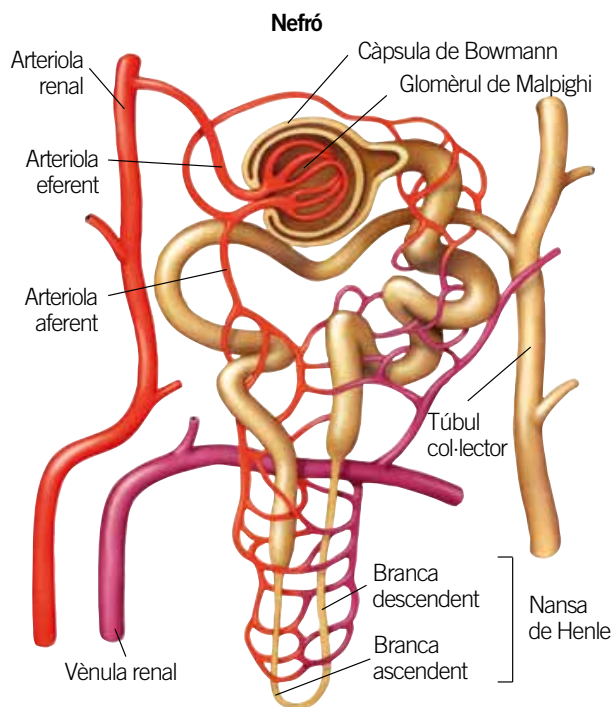

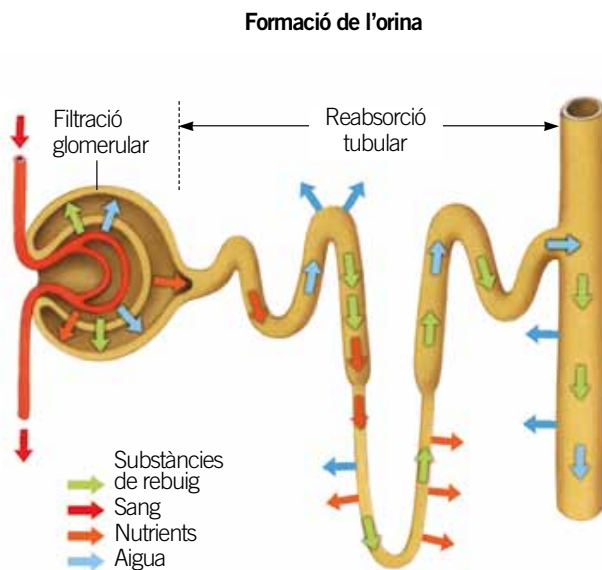

L'aparell circulatori

SISTEMA ARTERIAL I VENÓS

SISTEMA LIMFÀTIC

Venes

Artèries



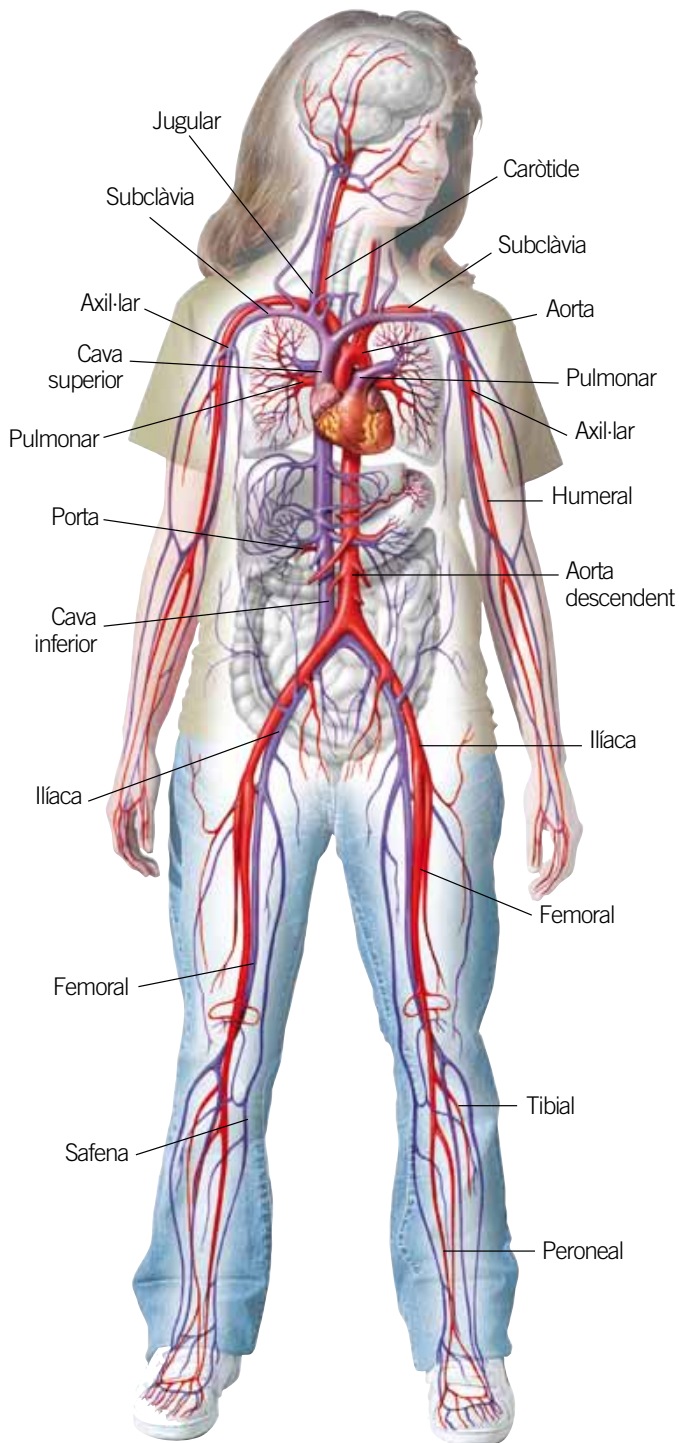

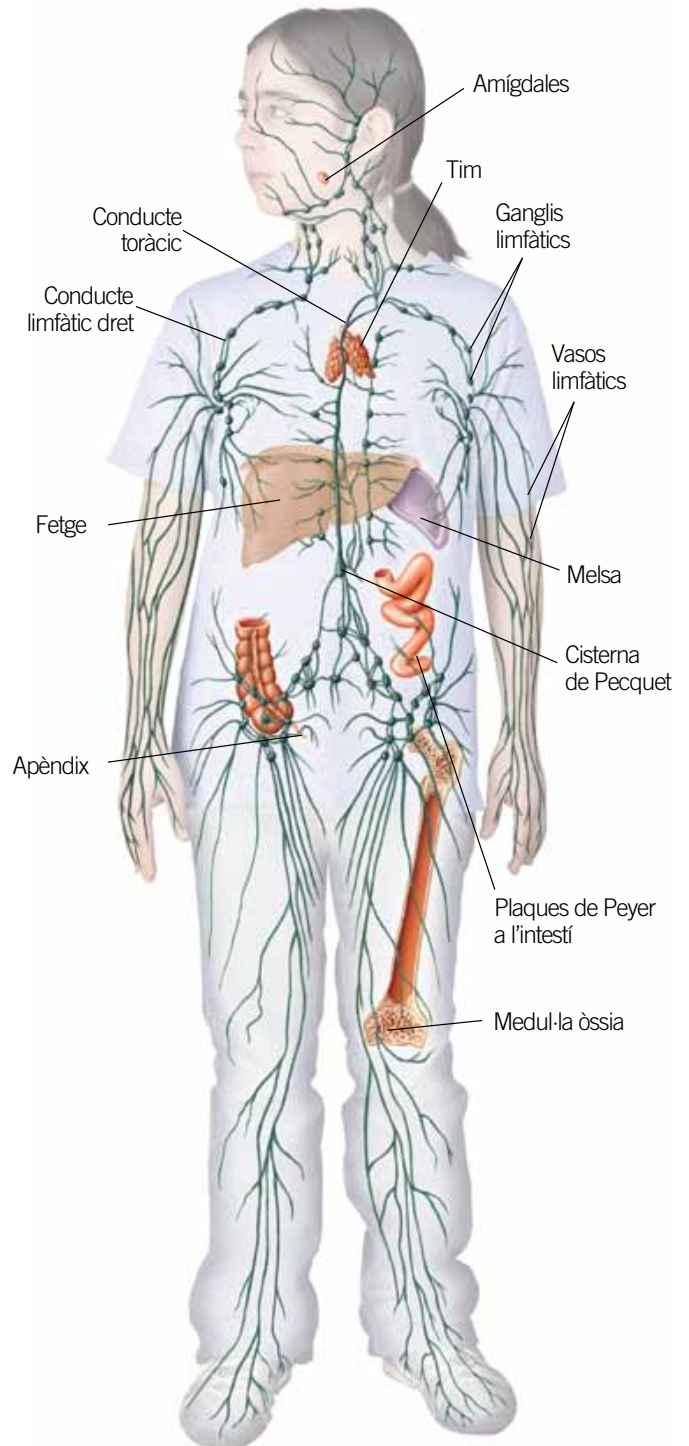

L'aparell circulatori



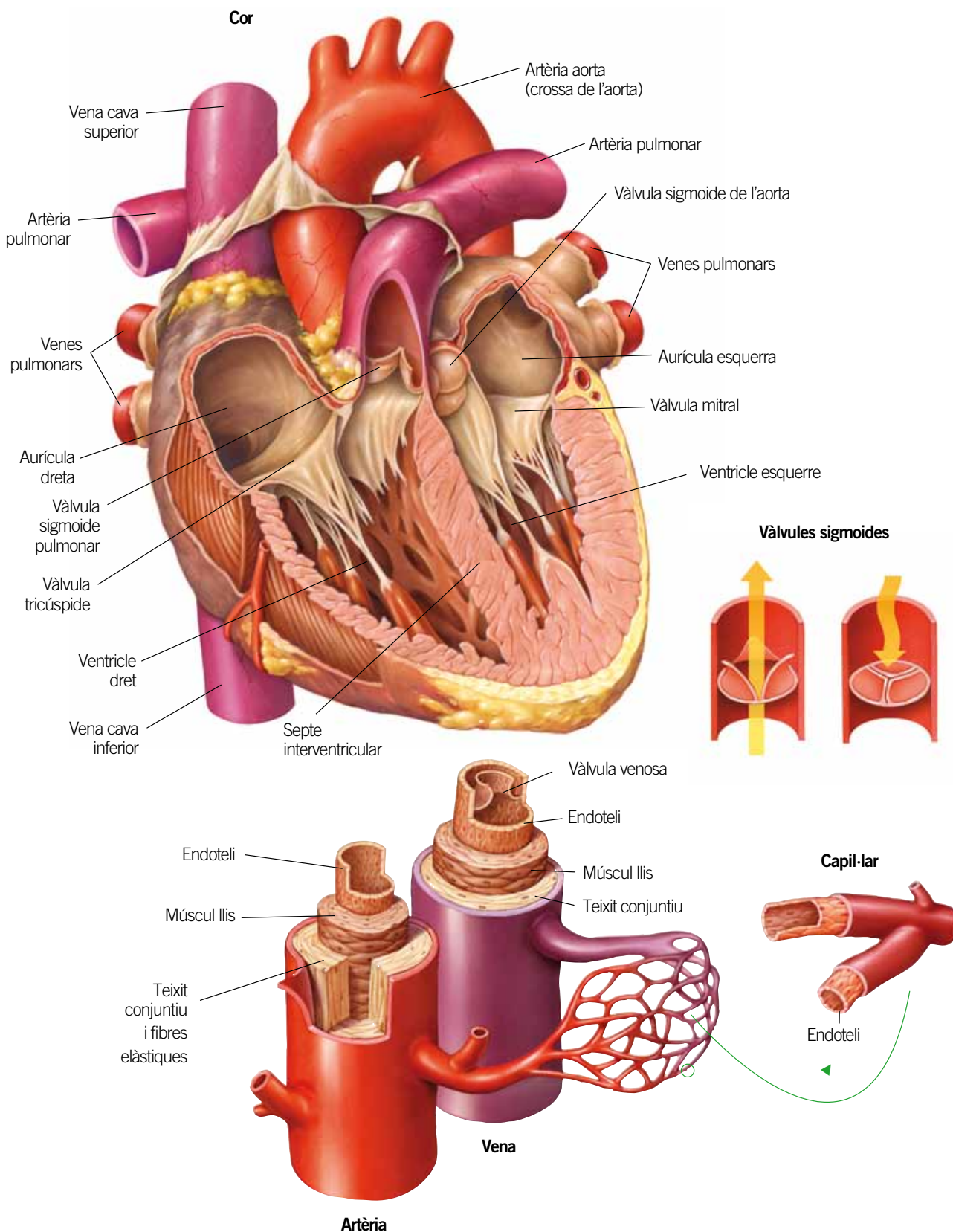

El sistema nerviós



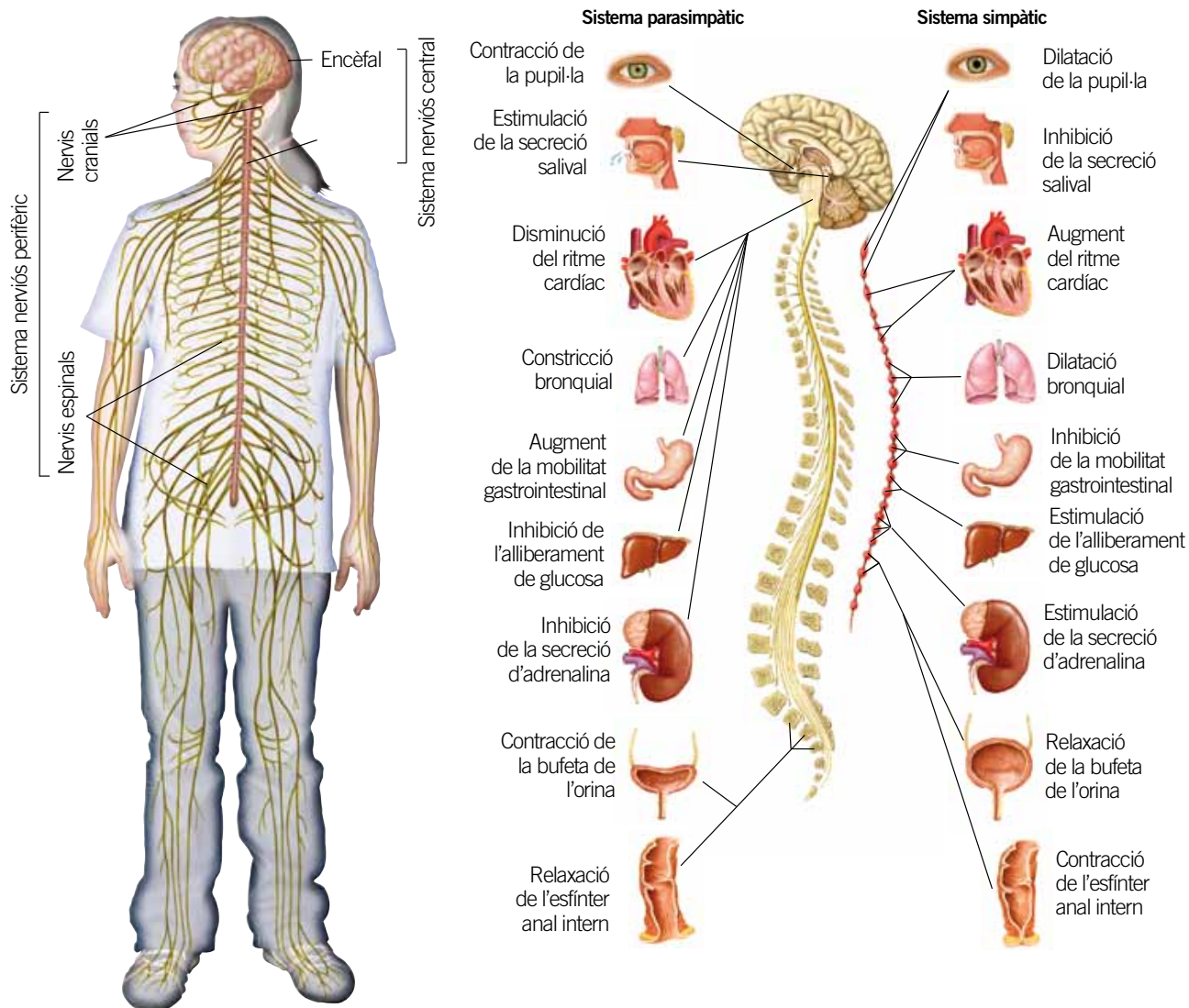

Encèfal (tall sagital)



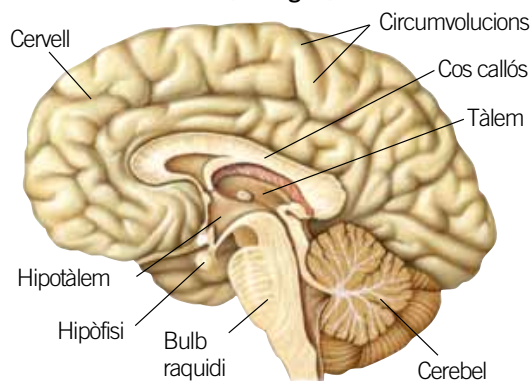

Medul·la espinal



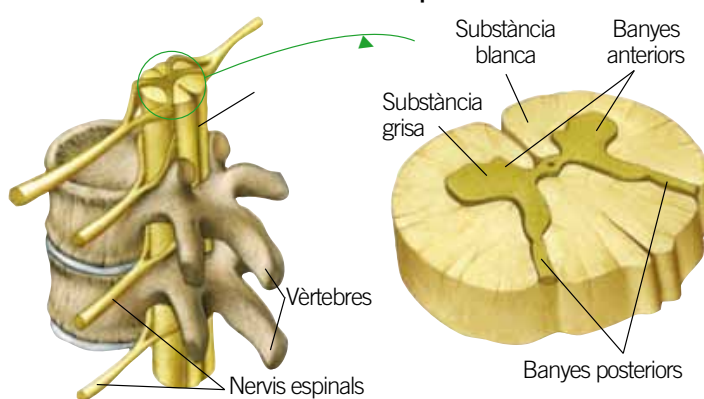

El sistema endocrí



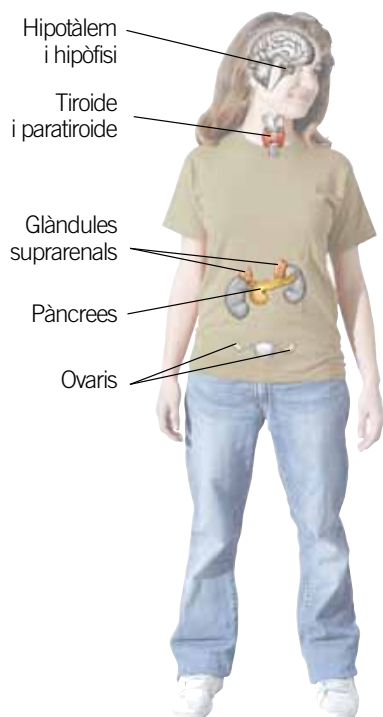

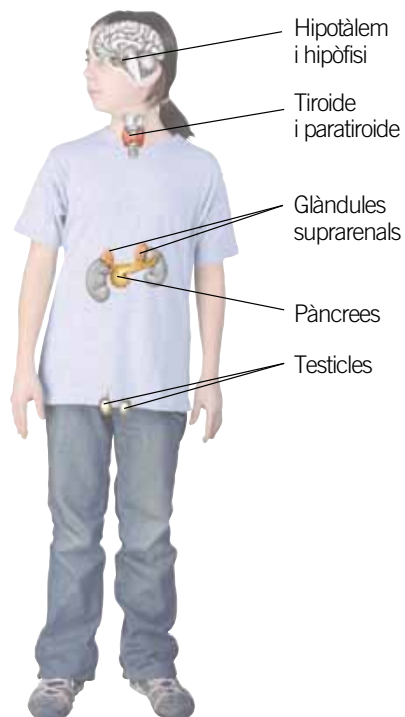

Hipotàlem i hipòfisi



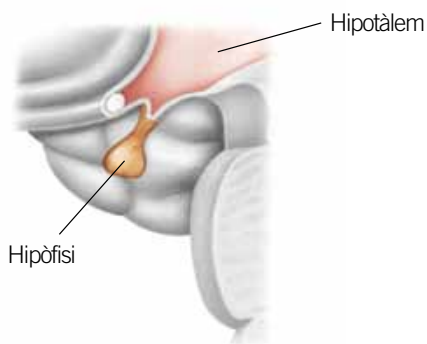

Tiroide i paratiroides



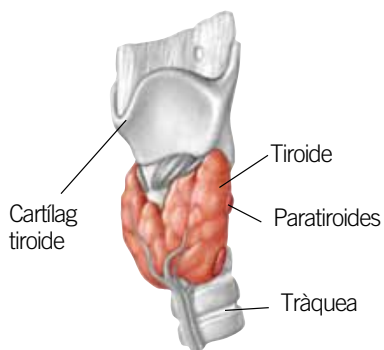

Glàndules suprarenals



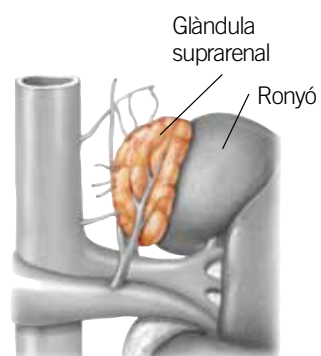

Ovaris



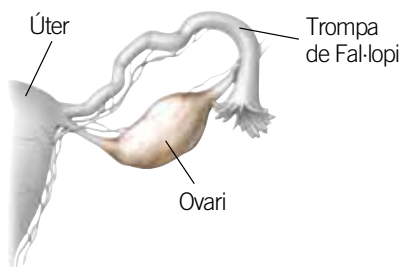

Pàncrees

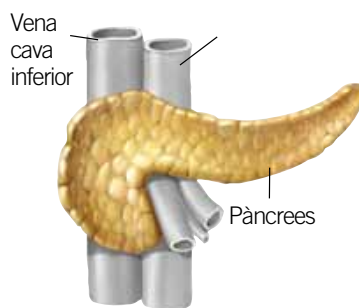

Testicles

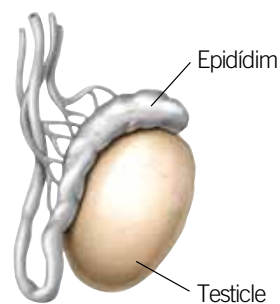

Els òrgans dels sentits

Globus ocular



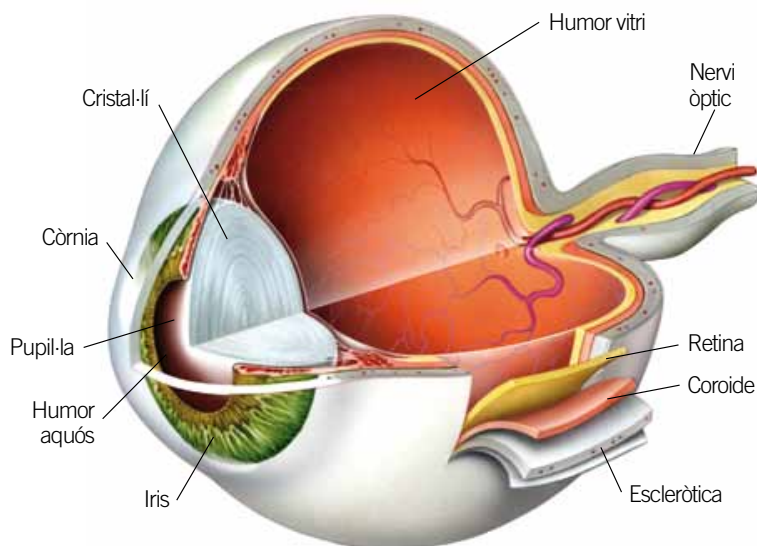

Òrgans annexos



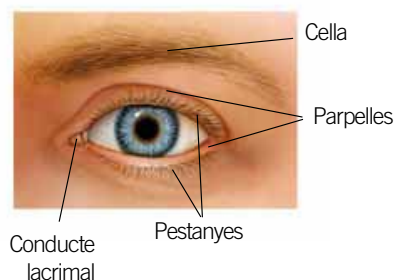

Òrgan olfatori



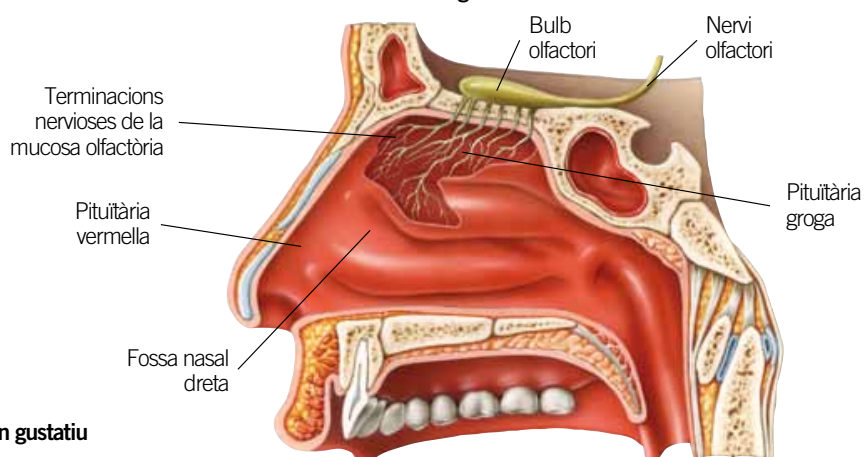

Òrgan gustatiu

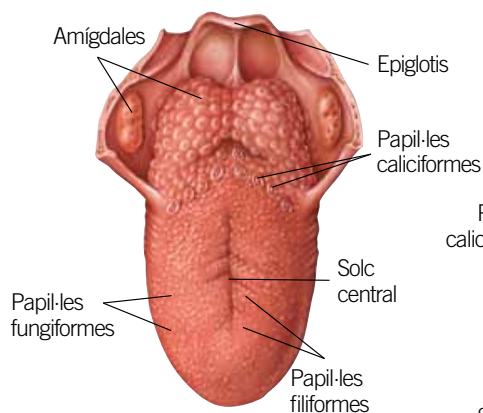

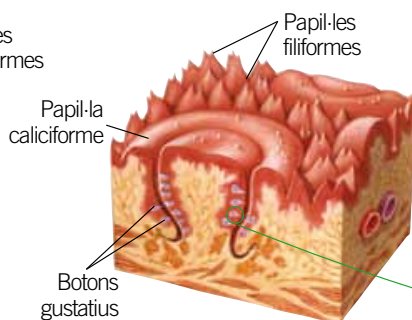

Botó gustatiu

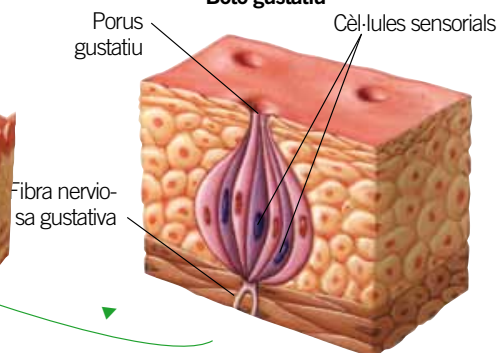

Els òrgans dels sentits

Òrgan auditiu



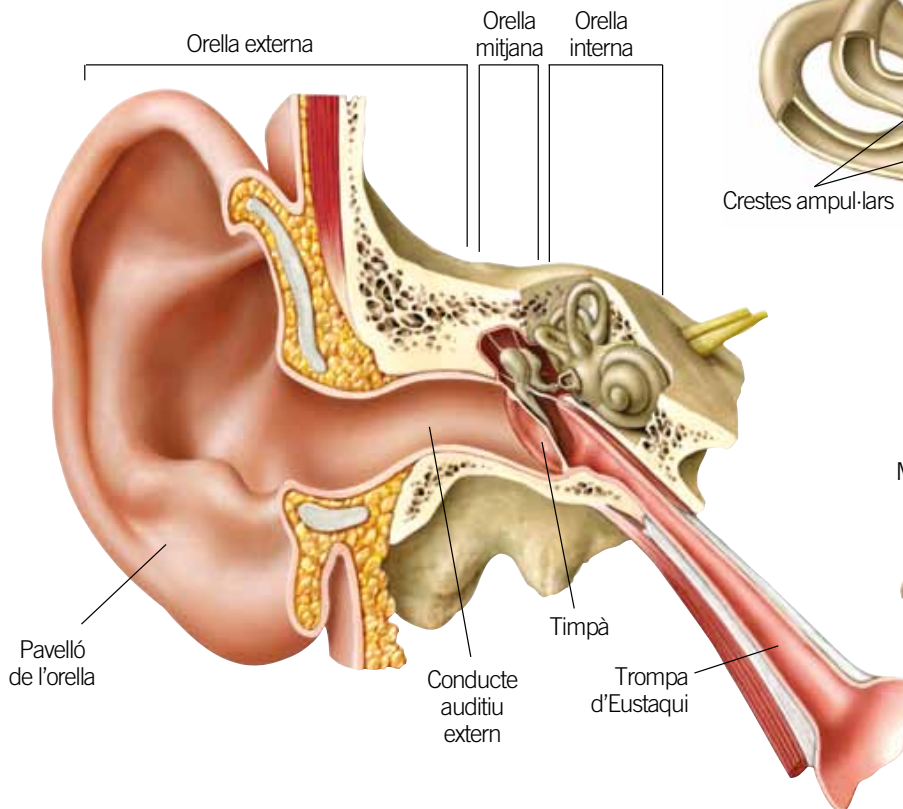

Orella interna



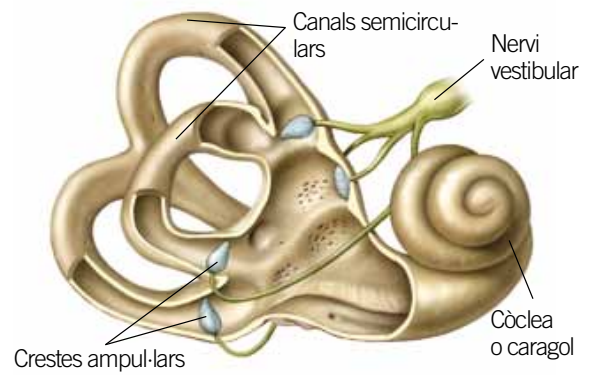

Ossets de l'orella mitjana



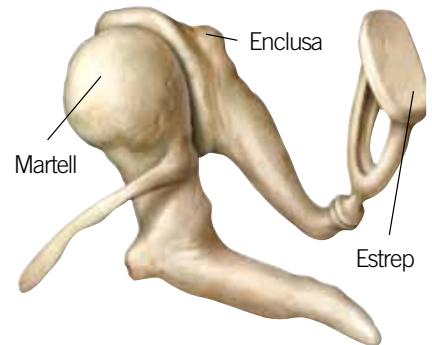

Òrgan del tacte



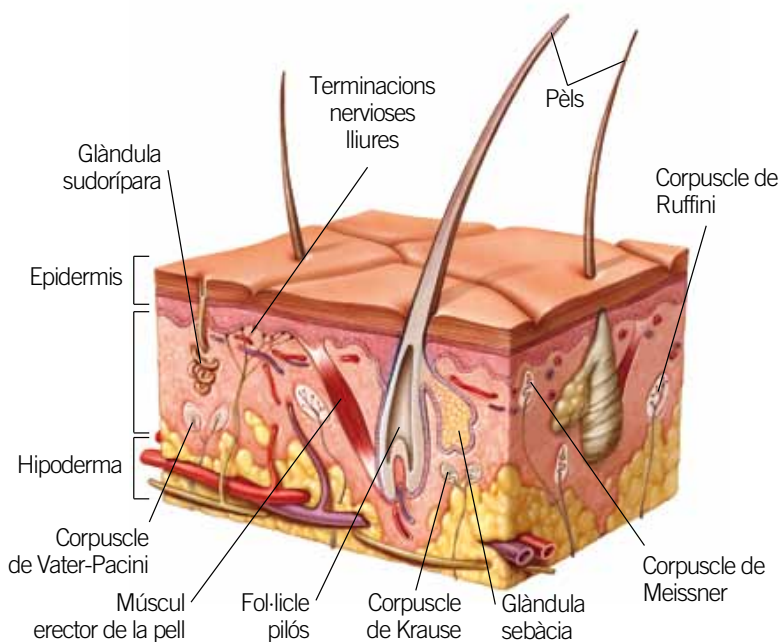

Terminacions nervioses lliures



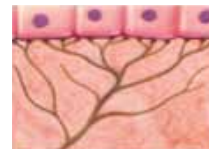

Corpuscle de Vater-Pacini



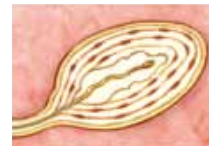

Corpuscle de Krause



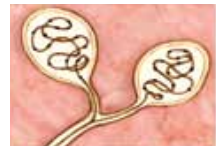

Corpuscle de Meissner



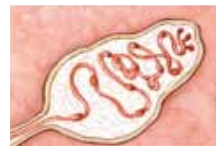

Corpuscle de Ruffini

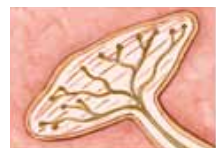

El sistema muscular

MÚSCULS EXTERNS

Vista dorsal

MÚSCULS INTERNS

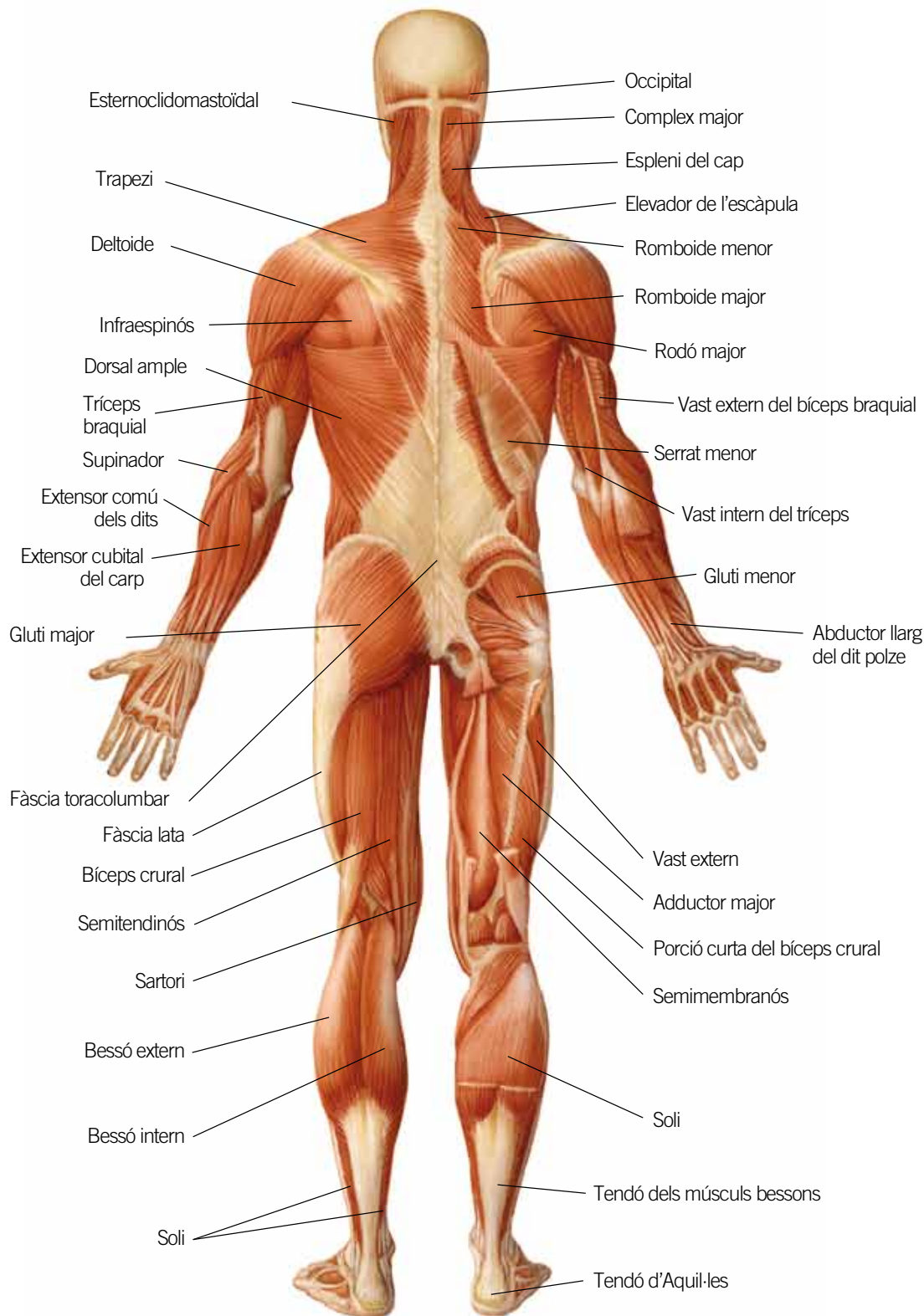

El sistema muscular

MÚSCULS INTERNS

Vista frontal

MÚSCULS EXTERNS



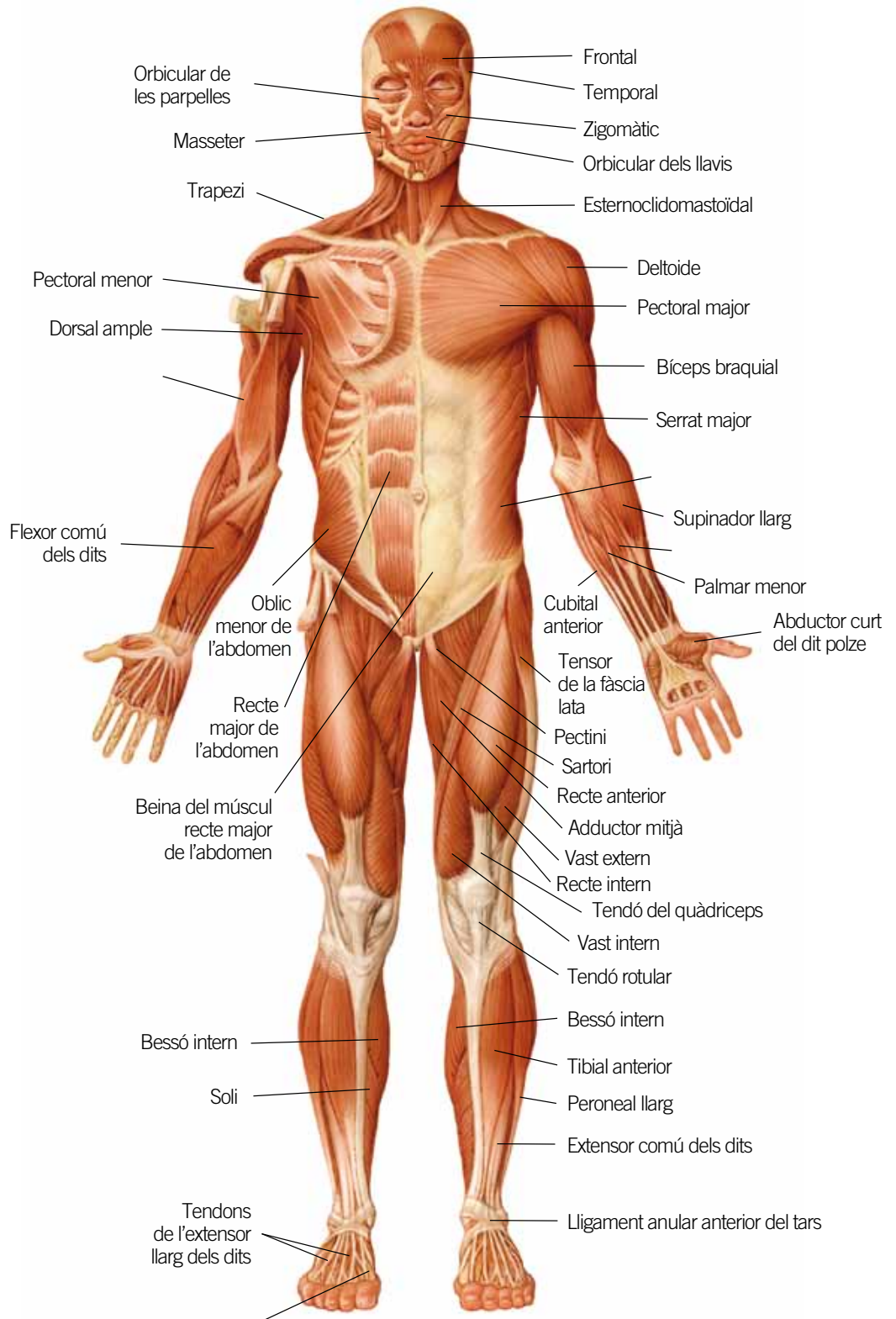

El sistema esquelètic

Vista anterior

Vista lateral esquerra



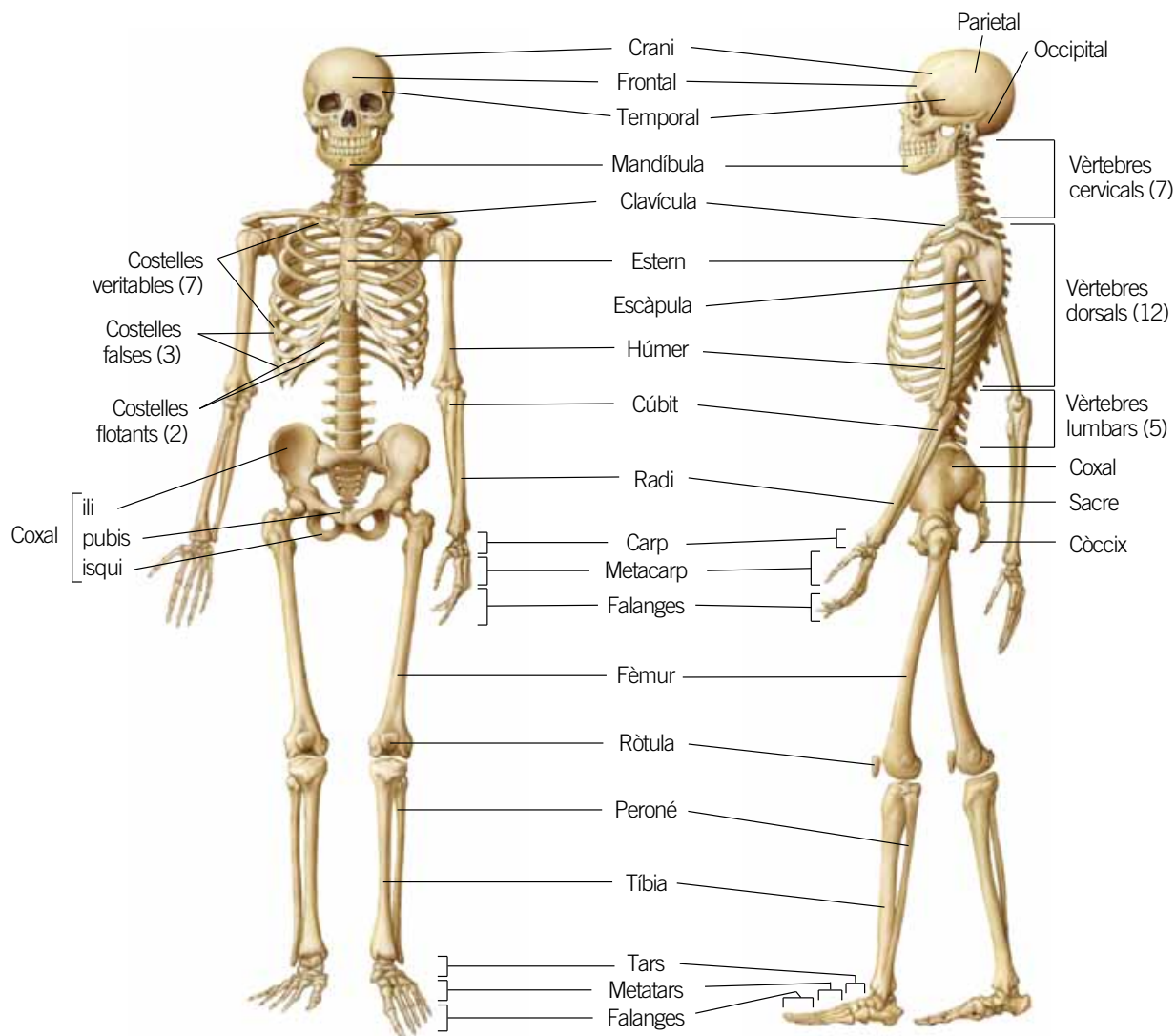

Carp i metacarp



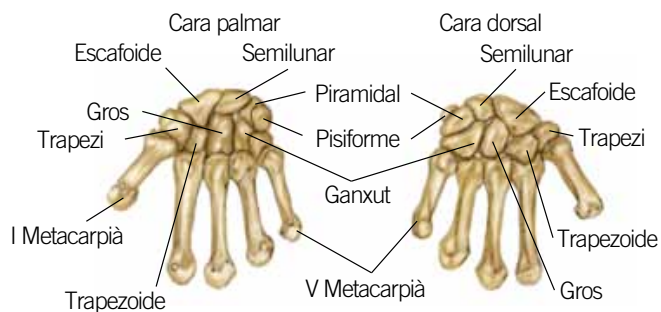

Tars i metatars



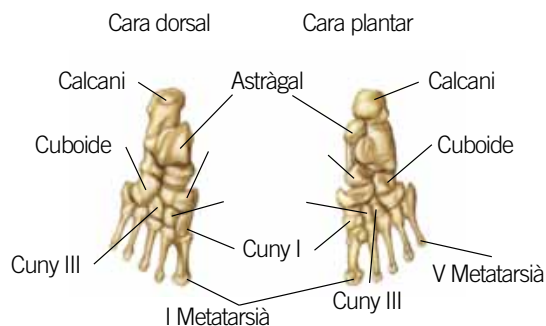

El sistema esquelètic



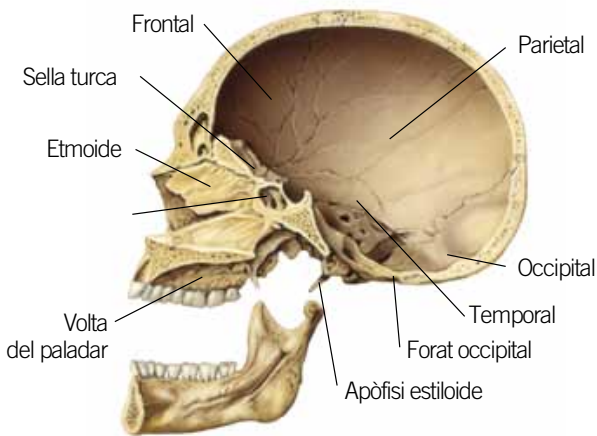

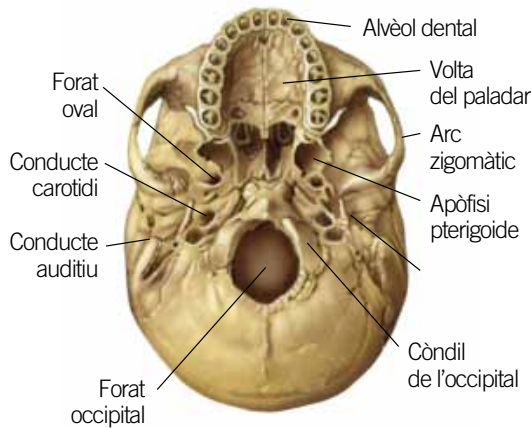

Columna vertebral



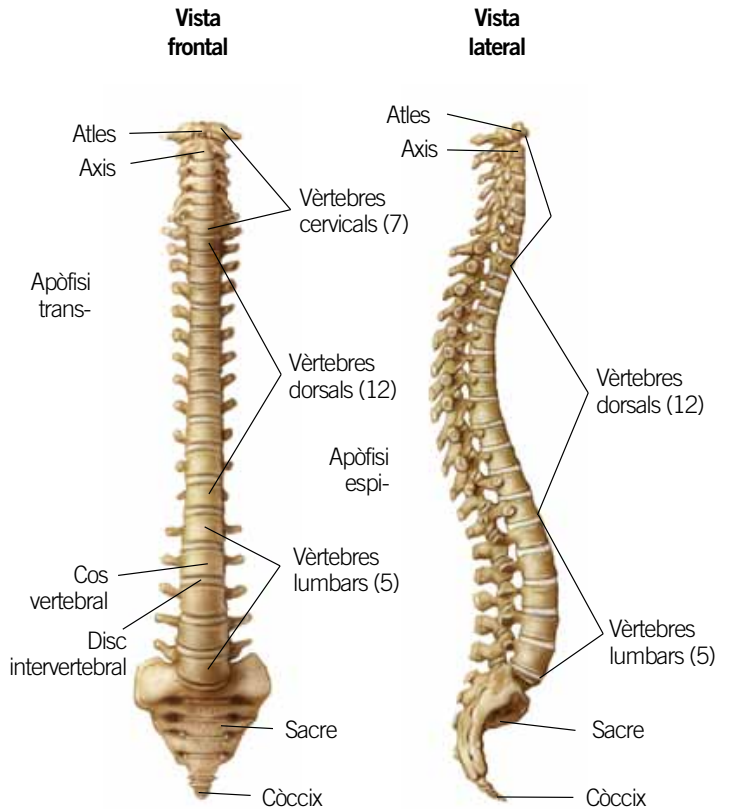

Articulació de l'espatlla



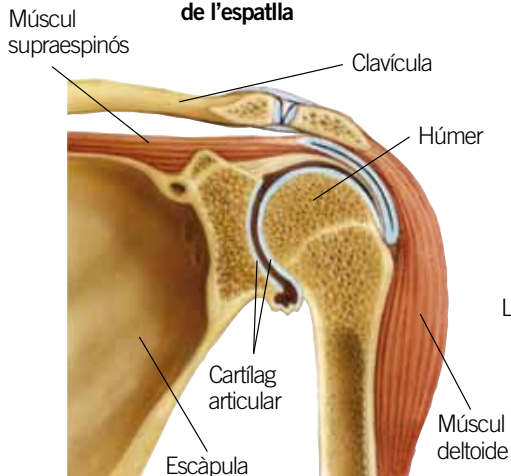

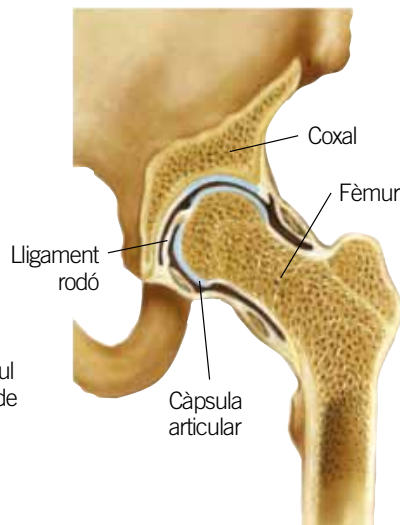

Articulació del genoll



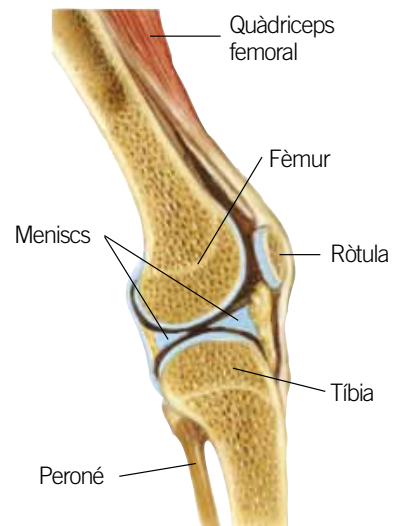

L'aparell reproductor masculí



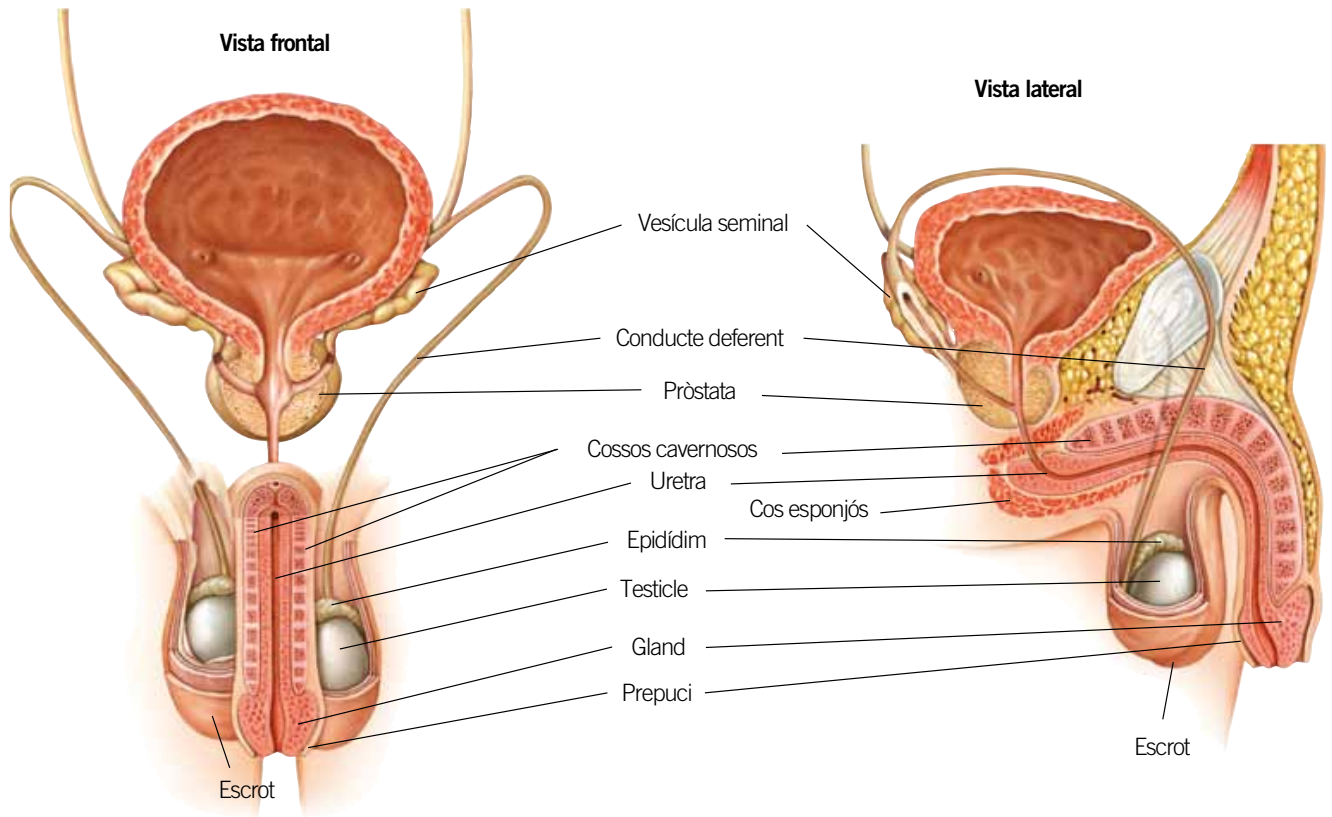

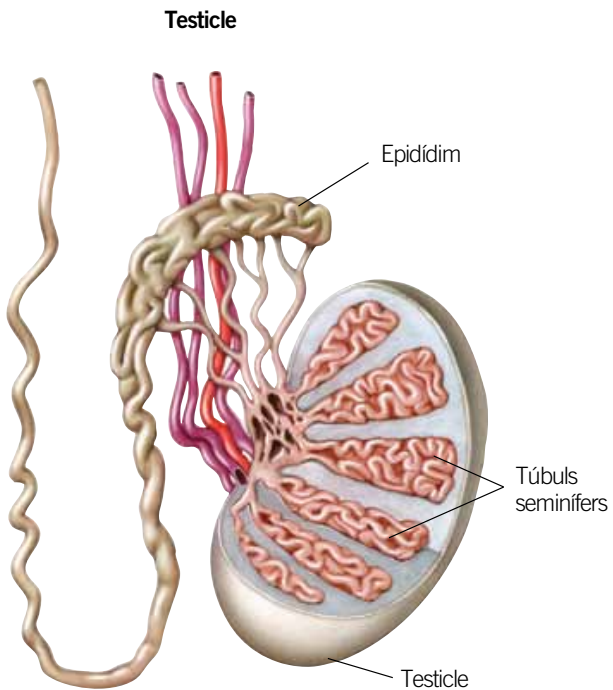

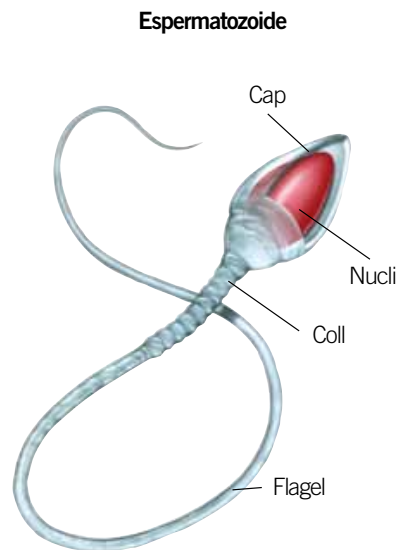

L'aparell reproductor femení



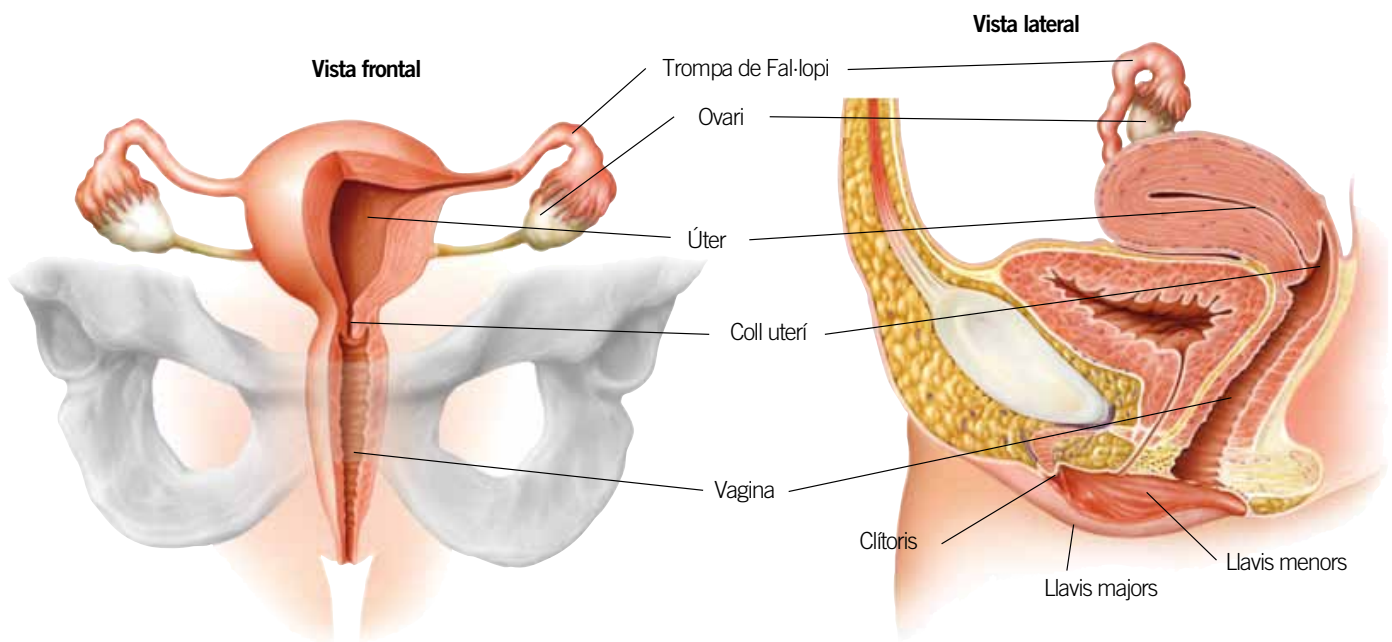

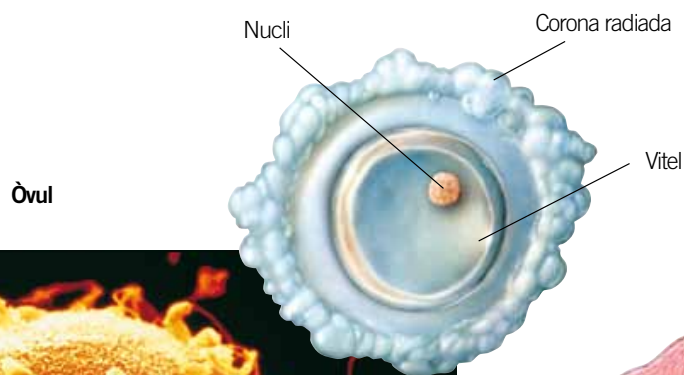

Òvul



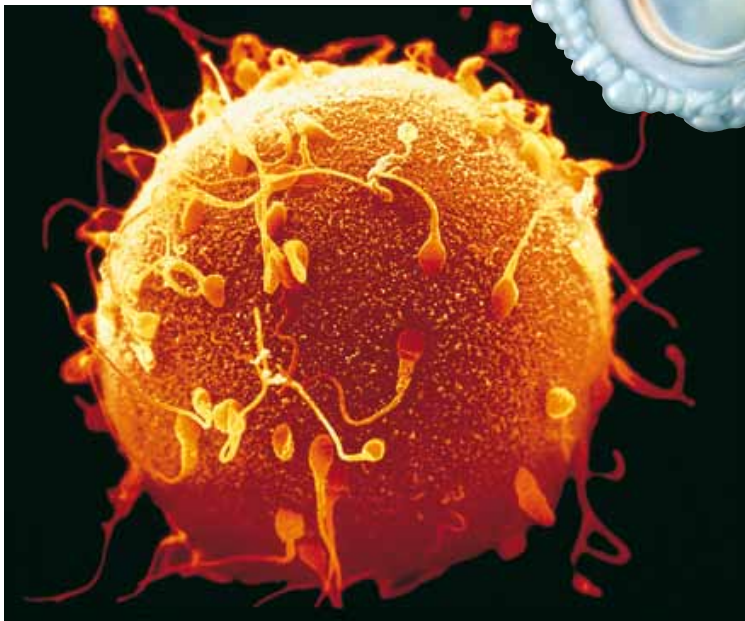

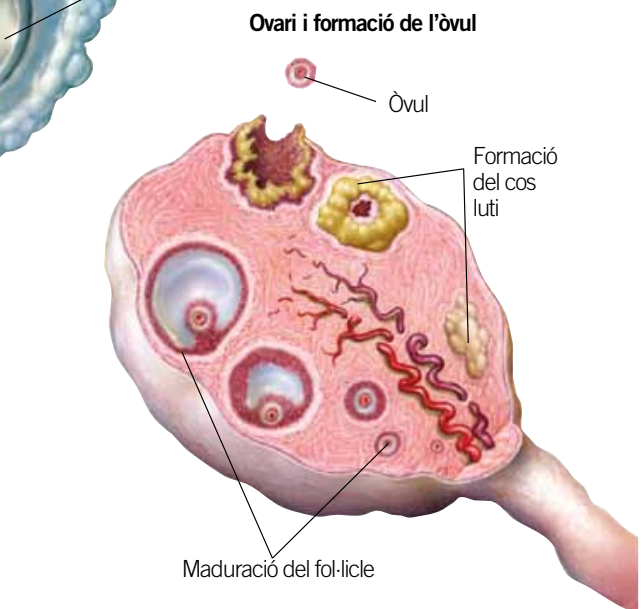

Microfotografia d'un òvul amb nombrosos espermatozoides adherits